

SARDS case report #7

Reversal of blindness and elevated adrenal activity in a Springer Spaniel with Sudden Acquired Retinal Degeneration

Caroline D. Levin RN
18709 S. Grasle Road
Oregon City, OR 97045
cdlevin@comcast.net
phone/fax 503-631-3491

For additional SARDS research please visit: www.petcarebooks.com/research.htm

ABSTRACT

Purpose. To describe the clinical and laboratory findings, treatment, and outcome of one dog affected with Sudden Acquired Retinal Degeneration (SARD). **Methods.** Animal studied: an eleven-year-old, male Springer Spaniel with PU/PD, lethargy, confusion, seizures, and head tics six weeks prior to SARD-onset. An ACTH test was negative for Cushing's disease. An endocrine-immune (E&I) panel indicated elevated total estrogen, low cortisol, and low immunoglobulins. The general practice veterinarian administered dexamethasone sulfate 2.2mg IM and triamcinolone acetonide 0.5mg IM; followed by medrol 3mg PO SID, Soloxine 0.5mg BID, and Sulfasalazine 500mg PO BID. The owner prepared a home-cooked diet and dispensed magnesium taurinate one-half tablet SID, phosphatidylserine 200mg SID, and Cell Advance 880 one tablet BID. The E&I panel was repeated after six weeks. The owner declined a repeat electroretinogram. **Results.** E&I panel indicated improvement in all parameters. Total estrogen, IgG, and IgM were within normal limits. T3 and T4 levels rose toward mid-normal range. The owner reported complete resolution of PU/PD, lethargy, confusion, seizures, and head tics within three months of treatment. Shortly thereafter, the dog successfully negotiated an obstacle course administered by the general practice veterinarian. The owner described additional episodes of functional vision. **Conclusion.** Prompt treatment restored functional vision and alleviated signs of adrenal excess. Owners of SARD-affected dogs should be encouraged to pursue prompt estrogen/sex hormone testing for signs of elevated adrenal activity, and a comprehensive approach to adrenal and retinal complaints. The author discusses hormone replacement, dietary, and nutraceutical therapies.

Plain English translation

Six weeks before this dog was diagnosed with SARD he developed signs of excess adrenal gland activity, including excessive thirst and urination (PU/PD), lack of energy, confusion, seizures and head-tics (head-bobbing). The dog did not have Cushing's disease. Instead, his labwork showed low cortisol and *elevated estrogen*, which mimics many of the symptoms of cortisol.

The owner immediately switched the dog to a home-cooked diet. This was followed by hormone therapy to replace the low levels of cortisol. Finally, a variety of supplements were added to help protect the retina until hormone levels returned to normal. After three months, vision returned and adrenal symptoms resolved.

DESCRIPTION OF THE CASE

An 11-year-old neutered male Springer Spaniel presented with signs of elevated adrenal activity including PU/PD, lethargy, confusion, seizures, and head-tics. The owner described him as having been a “red itchy dog for years” with a history of skin, ear, and conjunctival infections. He was also described as having a “delicate stomach.” The general practice veterinarian ordered a thyroid panel, which found T3 and T4 within normal limits, but Free T4 below normal. (table 1) An ACTH-stimulation test was negative for Cushing’s disease. (table 2)

Table 1. Thyroid panel on Soloxine 0.5mg BID (Antech Diagnostics)

Thyroid panel	02-23-07	Normal range
T3	62	45-150 ng/dL
T4	1.7	1.0-4.0 ug/dL
Free T4 by equilibrium dialysis	3	8-40 pmol/L

Table 2. ACTH stimulation test (Antech Diagnostics)

ACTH stimulation test	03-08-07	Normal range
baseline cortisol	9.0	1-5 ug/dL
post-ACTH cortisol	16.8	5.5-20 ug/dL

Six weeks later the dog experienced bilateral vision loss and was diagnosed with Sudden Acquired Retinal Degeneration (SARD) via electroretinogram (ERG).

The owner switched the dog to a home-cooked diet consisting of approximately 50% (by volume) ground fruits and vegetables such as carrots, apples, bananas, green beans, broccoli, winter and summer squash; and 50% (by volume) protein sources such as ground beef, chicken, turkey, pork, eggs, and sardines. Protein sources were

This dog had a long history of digestive upset and skin allergies, which further suggested he didn’t have Cushing’s disease (excess cortisol). Cortisol is the anti-inflammatory hormone and would have soothed irritation. Estrogen, however, is the **pro**-inflammatory hormone. Inflammation is a common complaint when estrogen levels are high.

Low levels of “free T4” also suggest elevated estrogen as an underlying problem (estrogen binds with thyroid). Only a small percentage of thyroid hormone circulates “freely” in the body, that is, unbound by proteins. This is the portion the body can actually use. This dog had very little free T4 hormone available.

During adrenal exhaustion, some Cushing’s tests give faulty results. For example, in the urine cortisol/creatinine test, precursor hormones are falsely read as cortisol. If the same is true for the ACTH test, high baseline cortisol readings may be a combination of cortisol plus deoxycortisol. (figure 1)

ultimately restricted to ground pork, pork liver, and sardines as others were poorly tolerated and resulted in loose stools and flatulence. The diet was supplemented with Tums extra-strength (GlaxoSmithKline) three tablets SID as a source of dietary calcium.

Two weeks post SARD-onset, the general practice veterinarian ordered an endocrine-immune (E&I) panel. Results indicated elevated levels of total estrogen, and low levels of cortisol and immunoglobulins. T3 and T4 were within the bottom 18% of normal range. (table 3)

Table 3. Endocrine-immune panel (National Veterinary Diagnostic Services)

Hormone	04-17-07 (Initial)	06-12-07 (Follow-up)	Normal range
Cortisol	0.91	0.99	1.00-2.50 ug/dL
Total estrogen	25.04	24.92	20.00-25.00 pg/mL (males)
T3	105.49	109.34	100.00-200.00 ng/dL
T4	2.28	2.47	2.00-4.50 ug/dL
IgA	61	68	70-170 mg/dL
IgG	1025	1152	1,000-2,000 mg/dL
IgM	99	113	100-200 mg/dL

A comprehensive plan was initiated to address both adrenal and retinal complaints. The general practice veterinarian administered dexamethasone sulfate 2.2g IM (Antech) and triamcinolone acetonide 0.5 IM (Bristol-Myer Squibb). This was followed by medrol 3mg PO SID (Barr Laboratories) and Sulfasalazine 500mg PO BID (Qualitest Pharmaceuticals) given 30 minutes prior to oral hormone tablets for improved intestinal absorption. A pre-existing prescription for Soloxine 0.5mg BID (Daniels Pharmaceuticals) was maintained. One month subsequently, medrol was increased to 4mg PO SID.

In addition, the client dispensed magnesium taurinate (Nutraceutical Sciences Institute) one-half tablet SID, phosphatidylserine (Nutraceutical Sciences Institute) 200mg SID, and an antioxidant—Cell Advance 880 (VetriScience) one tablet BID. The E&I panel was repeated after six weeks. The owner declined a repeat electroretinogram.

Homemade diets should include a wide variety of ingredients. This dog had difficulty digesting a number of protein sources, so the owner limited them to those he tolerated best.

This dog had classic adrenal exhaustion: estrogen was high, cortisol and immunoglobulins were low. These immunoglobulins are the “soldiers” of the immune system. IgA lines the skin and mucous membranes. When IgA levels are low, irritants can pass deeper into the body-causing inflammation and infections (eye, bladder, skin and ear infections). Research tells us that the most common cause of high estrogen is low cortisol production.

This dog was given several very small cortisol replacement injections to calm the GI tract, after which, the body would be better able to absorb oral tablets. Several of these were supplements to protect the retina.

RESULTS

Repeat E&I panel indicated improvement in all parameters. Total estrogen, IgG, and IgM were within normal limits. T3 and T4 levels rose toward mid-normal range. PU/PD resolved one week after hormone replacement was initiated. Lethargy, confusion, seizures, and head tics resolved after three months.

At this time, the owner began reporting anecdotal episodes that suggested the return of functional vision. In the first incident she picked up a bottle of imitation butter at the dinner table, which caused the dog to run and hide. She stated that in the past she had “disciplined him with a water squirt bottle, which he hated.”

The dog successfully negotiated an obstacle course in the veterinary clinic exam room, moving to avoid obstacles. The general practice veterinarian confirmed a degree of functional vision.

Shortly thereafter, the dog was relocated to a summer residence. The owner described the dog successfully “maneuvering through trees and picnic tables” and that he was “able to see the porch steps, the edge of the porch, and edge of the dock.”

Nine months after SARD onset the owner described the dog’s vision as intact but slightly deteriorated, “He sees movement mostly and it is definitely linked to bright lighting conditions.”

DISCUSSION

Dogs affected with SARD routinely present with signs suggestive of hypercortisolism (1,2,3,4,5) but only a minority are diagnosed with Cushing’s disease. (2,6) Early on, researchers speculated that this hypercortisolism was the physiological response to some unidentified stress (5). SARD-affected dogs also demonstrate elevated levels of adrenal sex hormones (androstenedione, estradiol, progesterones, and testosterone) within the first year of blindness. (7,8) One explanation for this pattern of events is Selye’s model of stress adaptation, which describes the progression from adrenal gland hyperactivity (hypercortisolism) to adrenal gland exhaustion (cortisol insufficiency). In Selye’s model, adrenal activity is marked by three stages: alarm, resistance, and exhaustion. (9)

During the alarm phase the body responds to stressors with increased hypothalamic-pituitary-adrenal (HPA) activity and cortisol secretion. Cortisol production returns to normal when the stressor is resolved. This is the normal, healthy response to psychological and physical stressors (irritation).

The owner declined to return to the veterinary ophthalmology clinic. She described the long trip as “extremely stressful to the dog” and she chose not to risk his current level of vision to any effects that stress might have upon him.

Hans Selye is known as the “father of endocrinology”. Many people know his stress response as the fight or flight reaction.

In the first phase of Selye’s stress response, the adrenal glands increase cortisol production when faced with a short-term stress or irritant. When that stressor stops, hormone levels drop back to normal.

The resistance phase occurs following a prolonged period of stress. Elevated cortisol production continues but falls to a level only slightly above normal. The HPA feedback loop fails. Cortisol production continues unabated. (10)

In the final phase—exhaustion—the adrenal glands are unable to sustain elevated cortisol production. Clinical signs result from accumulating levels of precursors, such as 11-deoxycortisol, and sex-hormones, such as androstenedione, estradiol, and estrone. (figure 1) This pattern has been recently identified in SARD-affected dogs. (11,12)

Figure 1. Sex-hormone accumulation during adreno-cortical exhaustion



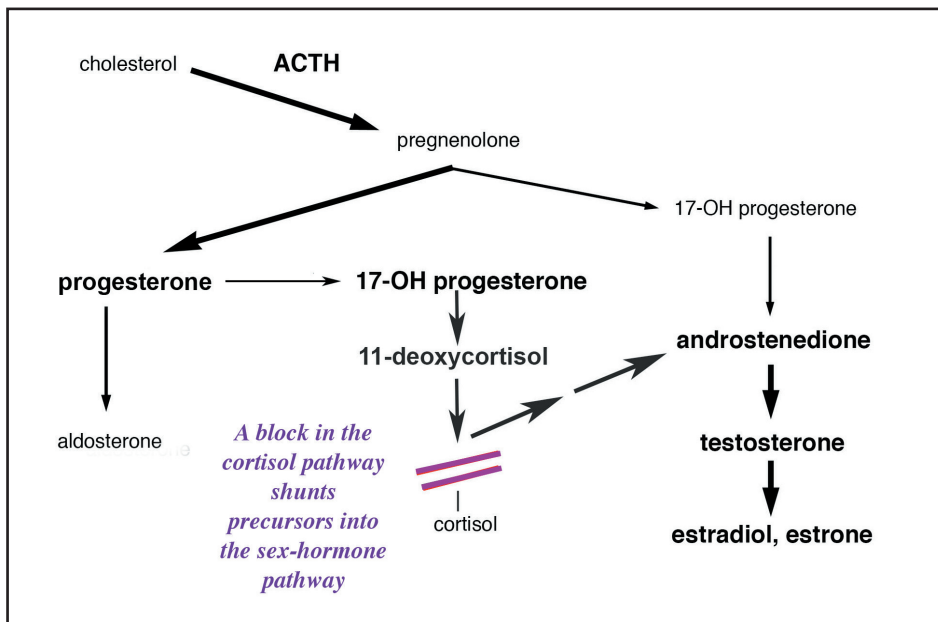

Hormone activity during adrenal exhaustion

Hyperestrogenism produces effects similar to hypercortisolism including, fatigue, confusion, depression, agitation, pancreatitis, and seizures in humans, (13-20) renal disease, bone marrow depression, and anemia in dogs (20,21,23); immunoglobulin suppression, hepatic dysfunction, increased mast cell activity, and thyroid binding in both species. (12,16,24,25) Estrogen-treated rats experience PU/PD and an inability to concentrate urine. (26,27) Increases in related sex-hormones, such as progesterone, androstenedione, and testosterone cause increased heat intolerance, acne, obesity, and alterations in coat growth. (28, 29, 30)

However, if stress or irritation is unending the adrenal glands get stuck in “overdrive” pumping out more cortisol than is necessary.

Over time the adrenal glands simply become exhausted from this effort. They can no longer convert the precursor hormones (the building blocks) into cortisol. These precursors pile up and spill over into the adjacent pathway—the sex hormone pathway. The end result is high levels of estrogen and other sex hormones.

Excess estrogen causes symptoms very similar to excess cortisol. This is why it’s often mistaken for Cushing’s disease. Some of these symptoms include high levels of: triglycerides, cholesterol, lipase, and liver enzymes; elevated BUN, creatinine or proteinuria; increased histamine release (allergies, red eyes); low immunoglobulin levels (cancer and autoimmune disease); and incontinence.

As other sex hormones rise, they cause excessive panting, excessive hunger, weight gain, and changes in the how the coat grows.

Severely depleted cortisol, causes anorexia, abdominal pain, weight loss, vomiting, diarrhea, organ failure, and weakness. Without treatment, severe hypocortisolism is fatal. (31,32) Based on clinical presentation and laboratory findings, this dog experienced the adrenal exhaustion phase at the onset of SARD. (table 4)

Table 4. Overview of clinical presentation, diagnostics, and corresponding adrenal activity

	February 2007	March 2007	April 2007	May 2007	June 2007
Clinical signs	PU/PD lethargy confusion seizures head-tics	PU/PD lethargy confusion seizures head-tics	PU/PD lethargy confusion seizures head-tics	lethargy confusion seizures head-tics	none
Diagnostics	ACTH: Normal				
			estrogen: H cortisol: L IgA: L IgG: N IgM: L		estrogen: N cortisol: L IgA: L IgG: N IgM: N
Adrenal activity					
Adrenal exhaustion — initial —	Adrenal exhaustion — advanced —		Recovery		
Following a prolonged period of stress or irritation, adrenal gland function becomes exhausted. Cortisol production begins to fail. Previously elevated levels of cortisol temporarily drop within the normal range.	As adrenal exhaustion progresses, cortisol levels drop below normal. The brain attempts to increase cortisol production (via continual ACTH secretion). This only increases levels of precursors and sex-hormones (estrogen, progesterone, and androgens). Elevated sex-hormones cause clinical signs that mimic Cushing's disease. During this phase, adrenal glands may still be able to "rise to the challenge" of an ACTH test, but they produce insufficient cortisol for daily needs.		The hypothalamus, perceives the presence of prescription glucocorticoids and reduces ACTH stimulation. Exhausted adrenal glands relax. Estrogen levels return to normal. Clinical signs improve. Prompt treatment of adrenal dysfunction may reduce photoreceptor calcium influx, thereby sparing some cells from destruction.		

Retinal activity during adrenal exhaustion

Apoptosis is a common final pathway in multiple retinal disorders including SARD. (33) It is also prevalent in other systems such as the central nervous system and immune system. Apoptosis is modulated in these systems is by steroid hormones such as cortisol and sex hormones. (34,35)

Retinal photoreceptor cell membranes contain gated ion channels, which control the influx of calcium ions (Ca^{++}) into these cells. In photoreceptor outer segments, Ca^{++} controls light adaptation. In photoreceptor inner segments, Ca^{++} regulates cell metabolism, glutamate release, gene expression, and cell death. (36)

In pathological conditions of steroid hormone excess, Ca^{++} influx increases. Elevations in intracellular calcium, along with pro-oxidants, neurotoxins, and ischemia damage the cell mitochondria. Caspases and other apoptosis-inducing factors are then released, degrading cellular components. (37) In SARD cases, retinal abnormalities typically do not develop until weeks or months after SARD onset, indicating that apoptosis is not immediate. (2,3)

Therapies utilized in this case

The goal of therapy was threefold: correct adrenal dysfunction, stabilize retinal cell membranes, and protect internal photoreceptor cell structures. The author speculated that if cellular structures were protected from damage while hormone levels normalized, some photoreceptor cells might be spared from destruction.

Commercial pet food may act as a chronic irritant in some dogs and a causal factor in adrenal exhaustion and the resulting sex-hormone excess. SARD-affected dogs fed homemade, grain-free meals, demonstrate fewer signs of elevated adrenal activity when compared to those eating commercial pet food. (38)

Low-dose glucocorticoid replacement therapy has been reported to reduce excess sex-hormone production in humans and SARD-affected dogs. (11,12,20,39-43) Normalizing levels of serum estrogen would be expected to normalize the rate of Ca^{++} influx, mitigating cellular damage.

Magnesium has long been reported to have membrane-stabilizing effects and to modulate cellular Ca^{++} influx. (44) When chelated with taurine, magnesium becomes highly absorbable (45) and provides a

In SARD cases, retinal cells are destroyed by a self-destruct message known as apoptosis. It starts like this:

When adrenal hormones are high they permit too much calcium into retinal cells. (A little calcium is necessary for vision but high levels damage the tiny internal organs of the cells.) Once these tiny organs are damaged, the self destruct message is put into action.

However, we also know that cell death is not immediate in SARD cases. There is a window of opportunity that spans from a few weeks to perhaps a few months. So *early treatment* is very important.

The treatment in this case had three goals:

- 1) Repair the adrenal problems (by reducing chronic irritants like processed pet-food) and restoring proper cortisol levels, which in turn, normalizes estrogen.

- 2) Reduce excess amounts of calcium that were likely flowing into the retinal cells (with the use of magnesium, taurine, etc.)

- 3) Protect the internal organs of the retinal cells until the hormone levels were back to normal.

source of taurine. This amino acid also acts as a membrane stabilizer, exhibits anti-apoptotic, and anti-oxidant activity in the rat retina. (46).

Adenosine, another amino acid, is reported to work in concert with magnesium and taurine. Adenosine inhibits glutamate-induced calcium influx and voltage-gated calcium currents in rat retinas. (47) Sardines and liver were provided once weekly as a dietary source of this amino acid.

The anti-oxidant properties of Vitamin A, C, and E in the human and rat retina are well described in the literature.

Phosphatidylserine (PS), an Omega-3 phospholipid, plays a key role in cellular metabolism and maintains membrane stability. In humans, stress and aging are associated with derangement of cell membrane lipid composition. Oral PS may improve clearance of intercellular waste products. (48)

It is worth clarifying the role of calcium in the therapies described here. Dietary calcium is a necessary nutrient for proper skeletal and dental health, and one not provided by a home-cooked diet, hence the addition of a calcium supplement. The aim of membrane-stabilizing therapies was to mitigate excessive levels of calcium from accumulating *within retinal photoreceptor cells*.

Normal levels of calcium in the bloodstream are not dangerous to retinal cells. It's only when more calcium than normal *is allowed to enter the cells of the retina* does it cause damage. This dog still needed calcium in the diet for healthy bones and teeth.

CONCLUSION

With treatment this dog regained a functional degree of vision and resolution in associated signs of adrenal excess. Whether this stemmed from prompt veterinary care, a comprehensive approach to treatment, or both remains unclear. Since photoreceptor cell death is not immediate in SARD, owners should be encouraged to pursue prompt estrogen/sex hormone testing and a comprehensive approach to both adrenal and retinal issues.

ACKNOWLEDGEMENTS

The author wishes to thank S. Schlueter DVM for her thoughtful and dedicated work in this case; E. Bentley DVM, A. vander Woerd DVM, K. Abrams DVM, E. Holt DVM, A. J. Simpson DVM, and W. Dean MD for discussing their work in this area.

REFERENCES

1. Acland GM, Irby NL, Aguirre GD, Gross S, Nitray SF, Notarfrancesco K. Sudden acquired retinal degeneration in the dog: clinical and morphologic characterizations of the "silent retina" syndrome. *Proceedings of the 15th Annual Meeting of the College of Veterinary Ophthalmologists* 1984; **15**: 86-104.
2. van der Woerd A, Nasisse MP, Davidson MG. Sudden Acquired Retinal Degeneration in the dog: clinical findings in 36 cases. *Progress in Comparative Ophthalmology* 1991; **1**: 11-18.
3. Vainisi SJ, Schmidt, GM, West CS, Anderson R, Herrmann H, Ketring K, Font RL. Metabolic toxic retinopathy preliminary report. *Proceedings of the 14th Annual Meeting of the College of Veterinary Ophthalmologists* 1983; **14**: 76-81.
4. Abrams KL, Gareen LF, Marchand KN. Factors associated with canine Sudden Acquired Retinal Degeneration Syndrome (SARDS): 350 cases (abstract). *Proceedings of the 32nd Annual Meeting of the College of Veterinary Ophthalmologists* 2001; **32**: 11.
5. Acland GM, Aguirre GD. Sudden Acquired Retinal Degeneration: clinical signs and diagnosis. *Proceedings of the 17th Annual Meeting of the College of Veterinary Ophthalmologists* 1986; **17**: 58-63.
6. Holt E, Feldman EC, Buyukmihci NC. The prevalence of hyperadrenocorticism (Cushing's syndrome) in dogs with sudden acquired retinal degeneration (SARD) (abstract). *Proceedings of the 30th Annual Meeting of the College of Veterinary Ophthalmologists* 1999; **30**: 35.
7. Carter RT, Bentley E, Oliver JW, Miller PE, Herring IP. Elevations in Adrenal Sex Hormones in Canine Sudden Acquired Retinal Degeneration Syndrome (SARDS) (abstract). *Proceedings of the 34th Annual Meeting of the College of Veterinary Ophthalmologists* 2003; **34**: 40.
8. Personal correspondence with E. Bentley DVM, June 3, 2005.
9. Selye H. *The Stress of Life* revised edition. McGraw-Hill, Incorporated: New York, 1976.
10. Young EA, Vasquez D. Hypercortisolemia, hippocampal glucocorticoid receptors, and fast feedback (abstract). *Molecular Psychiatry* 1996; **1**: 149-159.
11. Levin C. Sudden Acquired Retinal Degeneration, associated pattern of adrenal activity, and hormone replacement in three dogs – a retrospective study. *Proceedings of the 38th Annual Meeting of the College of Veterinary Ophthalmologists* 2007; **38**: 32.
12. Levin C. Sudden Acquired Retinal Degeneration, associated pattern of adrenal activity, and hormone replacement in a Brittany Spaniel – case report. *Proceedings of the 38th Annual Meeting of the College of Veterinary Ophthalmologists* 2007; **38**: 33.
13. Sohrabji F. Estrogen: a neuroprotective or proinflammatory hormone? Emerging evidence from reproductive aging models (abstract). *Annals of the New York Academy of Sciences* 2005; **1052**: 75-90.
14. Bush TL. The adverse effects of hormonal therapy (abstract). *Cardiology Clinics* 1986; **4**: 145-152.
15. Bagshaw S. The combined oral contraceptive. Risks and adverse effects in perspective (abstract). *Drug Safety* 1995; **12**: 91-96.
16. Rossi GV. Side-effects and possible complications of oral contraceptive drugs (abstract). *American Journal of Pharmacology* 1966, **138**: 127-136.

17. Foldvary-Schaefer N, Harden C, Herzog A, Falcone T. Hormones and seizures (abstract). *Cleveland Clinical Journal of Medicine* 2004; **71**: 11S-18S.
18. Goldenberg N, Wang P, Glueck CJ. An observational study of severe hypertriglyceridemia, hypertriglyceridemic acute pancreatitis, and failure of triglyceride-lowering therapy when estrogens are given to women with and without familial hypertriglyceridemia (abstract). *Clinica Chimica Acta: International Journal of Clinical Chemistry* 2003; **332**: 11-19.
19. Parker WA. Estrogen-induced pancreatitis (abstract). *Clinical Pharmacy* 1983; **2**: 75-79.
20. Johannsen TH, Ripa CP, Reinisch JM, Schwartz M, Mortensen EL, Main KM. Impaired cognitive function in women with congenital adrenal hyperplasia (abstract). *Journal of Clinical Endocrinology and Metabolism* 2006; **91**: 1376-1381.
21. Hart JE. Endocrine pathology of estrogens: species differences (abstract). *Pharmacology Therapeutics* 1990; **47**: 203-218.
22. Zayed I, van Esch E, McConnell RF. Systemic and histopathologic changes in beagle dogs after chronic daily oral administration of synthetic (ethinyl estradiol) or natural (estradiol) estrogens, with special reference to the kidney and thyroid (abstract). *Toxicologic Pathology* 1998; **26**: 730-741.
23. Acke E, Mooney C, Jones B. Oestrogen toxicity in a dog. *Irish Veterinary Journal* 2003; **56**: 465-468.
24. Vasiadi M, Kempuraj D, Boucher W, Kalogeroitros D, Theoharides TC. Progesterone inhibits mast cell secretion (abstract). *International Journal of Immunopathology and Pharmacology* 2006; **19**: 787-794.
25. Blum M, Zacharovich D, Pery J, Kitai E. Lowering effect of estrogen replacement treatment on immunoglobulins in menopausal women (abstract). *Revue française de gynécologie et d'obstétrique* 1990; **4**: 207-209.
26. Carlberg KA, Fregly MJ, Fahey M. Effects of chronic estrogen treatment on water exchange in rats (abstract). *American Journal of Physiology—Endocrinology and Metabolism* 1984; **247**: E101-E110.
27. Longhurst PA, Kauer J, Leggett RE, Levin RM. The influence of ovariectomy and estradiol replacement on urinary bladder function in rats (abstract). *Journal of Urology* 1992; **148**: 915-919.
28. Landau RL, Poulos JT. The metabolic influence of progestins (abstract). *Advances in Metabolic Disorders* 1971; **5**: 119-147.
29. Derman RJ. Effects of sex steroids on women's health: implications for practitioners (abstract). *American Journal of Medicine* 1995; **1A**: 137S-143S.
30. Naessen S, Carlstrom K, Garoff L, Glant R, Hirschberg AL. Polycystic ovary syndrome in bulimic women—an evaluation based on new diagnostic criteria (abstract). *Gynecological Endocrinology* 2002; **22**: 388-394.
31. Felman EC, Nelson RW. *Canine and Feline Endocrinology and Reproduction*, Third edition. Saunders, St. Louis, 2004.
32. Wilson W. Preventing a fatal outcome in Addison's disease. *Journal of the Academy of Physician's Assistants* 2004; **17**: 35-38.

33. Miller PE, Galbreath EJ, Kehren JC, Steinberg H, Dubielzig RR. Photoreceptor cell death by apoptosis in dogs with sudden acquired retinal degeneration syndrome (abstract). *American Journal of Veterinary Research* 1998; **59**: 149-152.
34. Guarneri P, Cascio C, Russo D, D'Agostino S, Drago G, Galizzi G, De Leo G, Piccoli P, Guarneri M, Guarneri R. Neurosteroids in the Retina (abstract). *Annals of the New York Academy of Science* 2003; **1007**: 117-128.
35. Kiess W, Gallaher B. Hormonal control of programmed cell death/apoptosis. *European Journal of Endocrinology* 1998; **138**: 482-491.
36. Krizaj D, Copenhagen DR. Calcium regulation in photoreceptors (abstract). *Frontiers in Bioscience* 2002; **7**: 2023-2044.
37. Reme CE, Grimm C, Hafezi F, Wenzel A, Williams TP. Apoptosis in the Retina: The Silent Death of Vision. *News in Physiological Sciences* 2000; **15**: 120-124.
38. Levin C. Environmental Factors and Signs of Hypercortisolism in Dogs affected with Sudden Acquired Retinal Degeneration (SARDS). *The Journal of the American Holistic Veterinary Medical Association* 2006; **24**: 11-19.
39. Deaton M, Glorioso JE, , Mclean, DB. Congenital Adrenal Hyperplasia—Not really a zebra. *American Family Physician* 1999; **59**: 1190-1196.
40. Warne GL, Grover S, Zajac JD. Hormonal therapies for individuals with intersex conditions: protocol for use (abstract). *Treatments in Endocrinology* 2005; **4**: 19-29.
41. Rosenfield RL, Lucky AW. Acne, hirsutism, and alopecia in adolescent girls. Clinical expressions of androgen excess (abstract). *Endocrinology and Metabolic Clinics of North America* 1993; **22**: 507-532.
42. Guthrie GP, Wilson EA, Quillen DL, Jawad MJ. Adrenal androgen excess and defective 11-beta-hydroxylation in women with idiopathic hirsutism (abstract). *Archives of Internal Medicine* 1982; **142**: 729-735.
43. Levin C. Hormone replacement in a Beagle affected with Sudden Acquired Retinal Degeneration Syndrome (SARDS). Pending publication in *Dogs, Diet, and Disease: An Owner's Guide to Diabetes Mellitus, Pancreatitis, Cushing's Disease and More*, Second edition. Lantern Publications, Oregon City, date TBA.
44. Porr PJ, Nechifor M, Durlach J. *Advances in Magnesium Research: New Data*. John Libbey Eurotext, Montrouge, France 2006.
45. Bac P, Herrenknecht C, Pages N, Dupont C, Durlach J. Reversible model of magnesium depletion induced by systemic kainic acid injection in magnesium-deficient rats: I--Comparative study of various magnesium salts (abstract). *Magnesium research* 1996 **4**: 281-91.
46. Xiaoping Y, Ka Chen, Na Wei, Qianyong Zhang, Jihuan Liu, Mantian Mi. Dietary taurine reduces retinal damage produced by photochemical stress via antioxidant and anti-apoptotic mechanisms in Sprague–Dawley rats (abstract). *British Journal of Nutrition* 2007, **98**: 711-719.
47. Hartwick AT, Lalonde MR, Barnes S, Baldrige WH. Adenosine A1-receptor modulation of glutamate-induced calcium influx in rat ganglion cells (abstract). *Investigative Ophthalmology and Visual Science* 2004; **45**: 3740-3748.
48. Cenacchi T, Baggio C, Palin E. Human tolerability of oral phosphatidylserine assessed through laboratory examinations (abstract). *Clinical Trials Journal* 1987 **24**: 125-130.